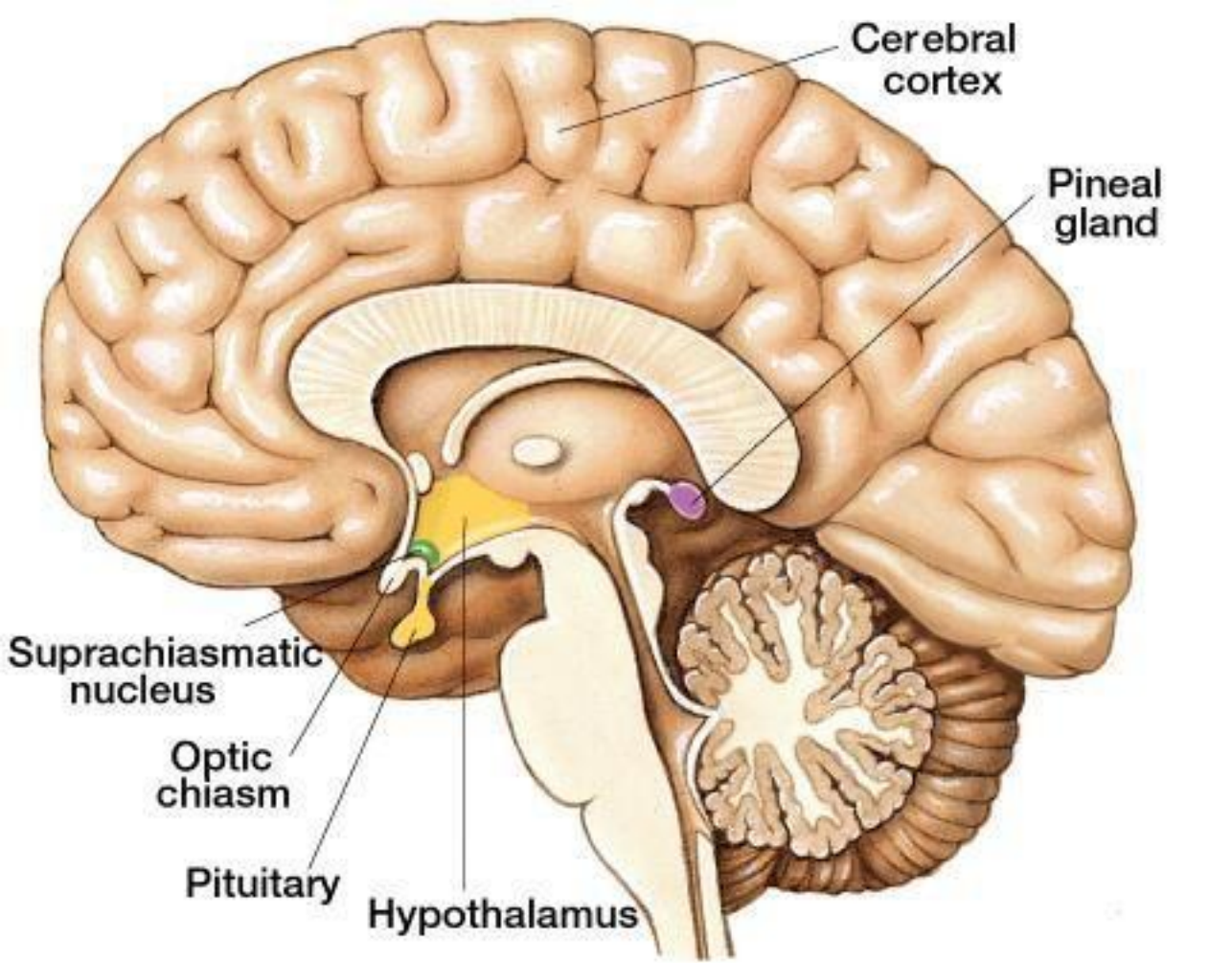
Cerebral cortex
Pineal gland
Suprachiasmatic nucleus
Optic chiasm
Pituitary
Hypothalamus

10/05/2009

©www.123rf.com